

ISSN: 2230-9926

Available online at http://www.journalijdr.com



International Journal of Development Research Vol. 14, Issue, 06, pp. 65887-65888, June, 2024 https://doi.org/10.37118/ijdr.28392.06.2024



RESEARCH ARTICLE OPEN ACCESS

AN UNUSUAL CASE OF CYSTIC LUNG DISEASE WITH SMALL CELL LUNG CANCER

*1Animesh Mandal, 2Ranjit Kumar Haldar, 3Dr. Swapnamoy Ghosh and 4Sayanta Bera

¹Assosciate Prof, Department of Respiratory Medicine, SSKM and IPGME&R, Kolkata; ²Assistant Prof, Department of Respiratory Medicine, SSKM and IPGME&R, Kolkata; ³(Junior Resident), Department of Respiratory Medicine, SSKM and IPGME&R, Kolkata; ⁴Jr Department of Pathology, IPGME&R and SSKMH, Kolkata

ARTICLE INFO

Article History:

Received 03rd March, 2024 Received in revised form 16th April, 2024 Accepted 19th May, 2024 Published online 28th June, 2024

Key Words:

Cystic lung disease, Hemoptysis and Weight Loss, Progressive Dyspneoa.

*Corresponding author: Animesh Mandal,

ABSTRACT

Cystic lung disease is nowadays being increasingly identified as newer diagnostics facilities are available. Cystic lung disease is a broad group starting from infection like pneumocystis to even malignancy. In our case a young female from Rural Bengal came with a history of cough and progressive dyspneoa for 3 years and hemoptysis and weight loss for 3 months. She had clubbing and on auscultation of chest bilateral basal crepts were heard. Her previous reports showed that she had done an HRCT thorax already 4 months ago which revealed a cystic lung disease. She was also positive for anti Scl 70 antibody and treatment with Sirolimus was given by Rheumatology department. However due to the presenting symptoms we did a new HRCT thorax which revealed a Lung mass that on CT true cut biopsy proved to be a Small Cell Lung Cancer . This is a proof that cystic lung disease if not investigated thoroughly and followed up regularly may be a misdiagnosed case of another lung disease that me land up disastrous.

Copyright©2024, Animesh Mandal et al. This is an open access article distributed under the Creative Commons Attribution License, which permits unrestricted use, distribution, and reproduction in any medium, provided the original work is properly cited.

Citation: Animesh Mandal, Ranjit Kumar Haldar, Dr. Swapnamoy Ghosh and Sayanta Bera, 2024. "An unusual case of cystic lung disease with small cell lung cancer". International Journal of Development Research, 14, (06), 65887-65888.

INTRODUCTION

Primary Lung cancer is bit uncommon in young non smoker women. Lung malignancy associated with cystic lesions in the lung is quite rare. Sometimes it is due to an underlying lymphangioleomyomatosis. Cystic Lung Malignancy is usually Adenocarcinoma. Management guidelines for indeterminate small solid pulmonary lesions are available for both clinical use and in the screening setting. This has led to more (serial) computed tomography (CT) imaging and more structured and uniform interpretation and surveillance of pulmonary nodules. Over a decade ago it emerged that beside solid nodules and masses a second group of morphologically distinct lung cancers existed; subsolid pulmonary malignancies. Instead of a solid nodular lung lesion, these present as persistent pure ground-glass or part-solid pulmonary nodules. This distinction is highly relevant in daily practice as the behaviour of subsolid lesions differs significantly from that of solid lesions, being more commonly adenocarcinomas and showing slower growth but higher malignancy rates than solid nodule.

CASE REPORT PROPER

A 34 year old female from rural part of West Bengal came to our OPD with a 3 year history of dry cough and exertional shortness of

breath of 3 years of MMRC Grade 2, hemoptysis for 3 months and significant weight loss .Patient gave no history of hematuria, fever, joint pain, Raynaud's phenomenon. She had history of dysphagia, dryness of mouth and progressive mouth shortening.

Patient was non diabetic non hypertensive, hypothyroid on L-Thyroxin 50mcg daily. On examination the patient was cachectic and had Clubbing. No neck nodes were palpable. Bilateral chest on auscultation showed decreased VBS with basal crepitation. Skin was not tightened, no ulcers visible in mouth. Other systems were not remarkable.

Investigations

Sputum reports proved AFB and CBNAAT to be negative. Thyroid profile, Ig E, IgG, Ferritin, were normal.

Patient had ANA 3 + Homogenous nuclear pattern, Anti SCL 70 positive, Anti Ds DNA, Histone were positive. Urine Routine was unremarkable

Echo-2d showed a PAH, with PASP 55 mm Hg.



Digital clubbing

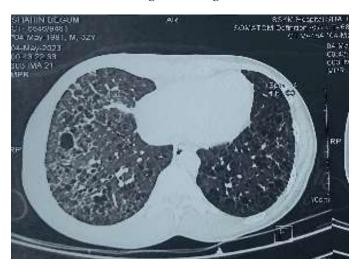

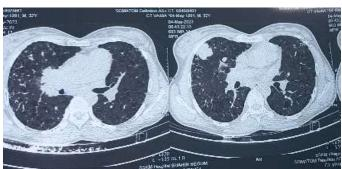

Microscopic appearance of biopsy sample

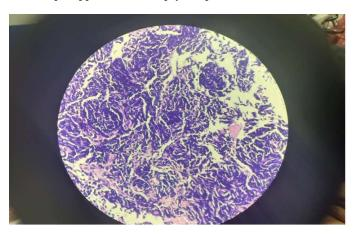

An HRCT chest (4th Nov 2022) showed that there were innumerable regular cysts diffusely distributed with GGO and Mosaic attenuation. A follow up HRCT scan showed multiple variable thin walled cysts bilaterally with an irregular lobulated soft tissue lesion of approximately 6cm *3.9 cm centered over right hilum extending to mediastinum and abutting SVC and arch of aorta with right upper lobe bronchus narrowing.

Multiple enlarged lymph nodes were seen.

ENDOBRONCHIAL BIOPSY from Right Intermediate Bronchus showed SMALL CELL LUNG CA with Synaptophysin and Chromogranin Positivity.

Treatment: Patient was referred to Radiotherapy Department who after evaluation have started her on Etoposide and Cisplatin therapy. Patient is still under follow up.

CONCLUSION

Even in CTD with established Cystic Lung Disorder there is chance of malignancy. Any acute detoriation, clubbing, weight loss, etc signifies a malignant transformation altogether.

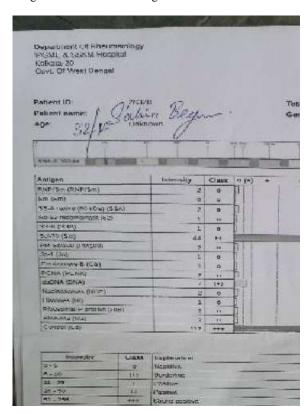

Report of ANA profile

REFERENCES

Gupta N, Vassallo R, Wikenheiser-Brokamp KA, et al. Diffuse cystic lung disease. Part I. *Am J Respir Crit Care Med.* 2015; 191(12):1354–66.

Stern E, Huseini T, Kuok Y, et al. Metastatic pancreatic carcinoma masquerading as cystic lung disease: a rare presentation 2017;5(5):e00246.

Zhang J, Zhao YL, Ye MX, et al. Rapidly progressive diffuse cystic lesions as a radiological hallmark of lung adenocarcinoma. *J Thorac Oncol.* 2012; 7(2):457–8.n. Respirology case reports.